# Musculoskeletal Infections

## Principles of Bone & Joint Infections

- •Osteomyelitis (OM) is an infection of bone and bone marrow.
- •Symptom may include pain in a specific bone with overlying redness, hotness, swelling, fever, and weakness.
- Onset may be sudden or gradual.
- •The long bones of the arms and legs are most commonly involved in **children**
- while the feet, spine, and hips are most commonly involved in adults.
- •The cause is usually a bacterial infection and rarely a fungal infection.

- •Risks for developing osteomyelitis include diabetes, intravenous drug use, prior removal of the spleen, and trauma to the area.
- •Diagnosis is typically suspected based on symptoms. This is then supported by blood tests, medical imaging, or bone biopsy.
- •Treatment often involves both antimicrobials and surgery.

It may occur via spread from the blood or from surrounding tissue

Routes of infection

- Hematogenous (most commonly. After a remote infection)
- Direct inoculation: open fractures, post surgical
- Direct spread: diabetic foot, pressure sore

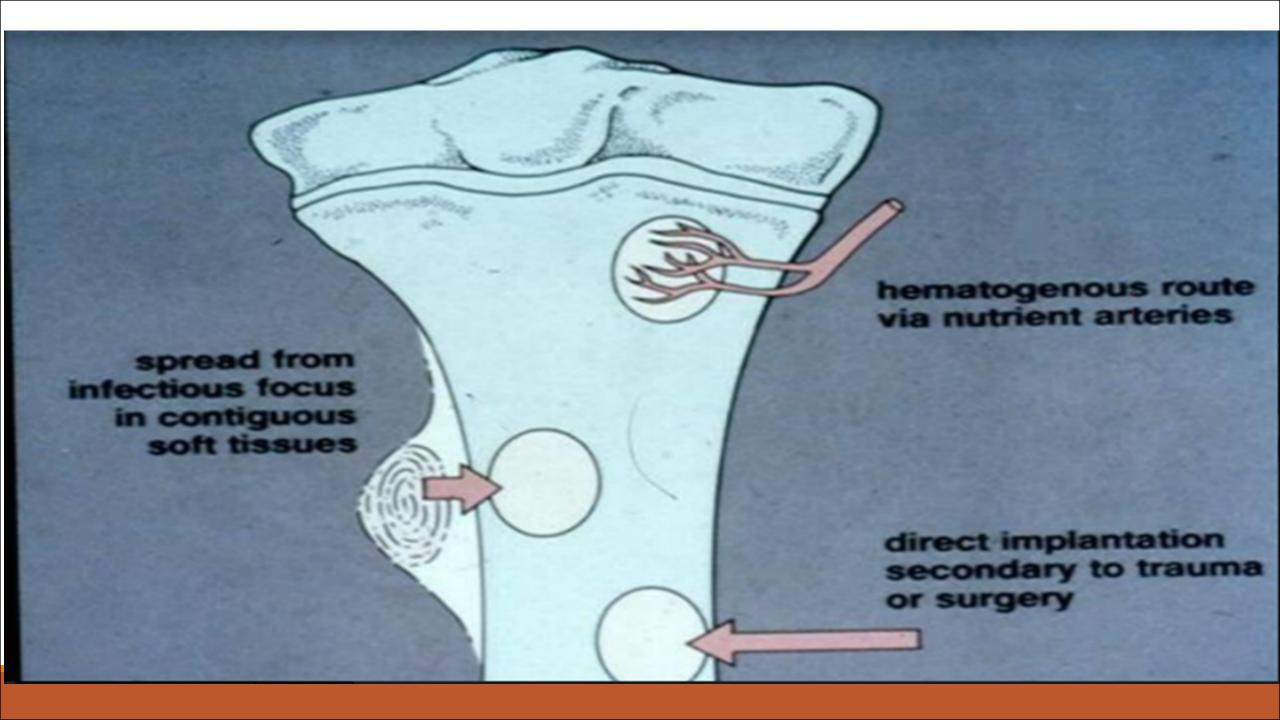

### **Bone infections:**

#### 1-Acute pyogenic infections (staph. Aureus):

- -Pus formation mainly as an abscess
- -May spread via lymphatics/blood

#### 2-Acute non-pyogenic infections (TB):

-formation of cellular granulomas

#### **3-Chronic infection:**

- -after an acute one, or start as a chronic
- -formation of granulation tissue & fibrosis will take place

### classifications

Based on the duration and type of symptoms

Acute : < 2 weeks</p>

•Chronic : > 2 weeks

# Acute Hematogenous Osteomyelitis

Usually is a disease of children

#### Causal organisms

- Staph. Aureus (M.C. in both adults and children .)
- S. pyogenes (found in chronic skin infections)
- S. pneumoniae
- H. infleunzae
- Gram –ve
- Anaerobes
- Salmonella especially in sickle cell disease

# Pathophysiology: Hematogenous Progression of Disease

Infection (regardless site) leading to inflammation and exudation

increase intra-osseous pressure and decrease in perfusion pressure

decrease in blood supply leading to ischemia

thrombosis from pus formation that digests the vessels wall in addition to stasis from its accumulation

Elevation of periosteum also will lead to decreased blood supply

#### ✓ all these changes lead to decrease in blood supply leading to :-

-ischemia and necrosis > **sequestrum** ( dead bone ) hyper dense collapsed trabeculae

New bone formation (the body reacts to the elevation of periosteum as if its a fracture )

- -The new bone formed is called involucrum ,(perioseal reaction)
- The increased blood flow will lead to hypo dense areas called rarefaction .

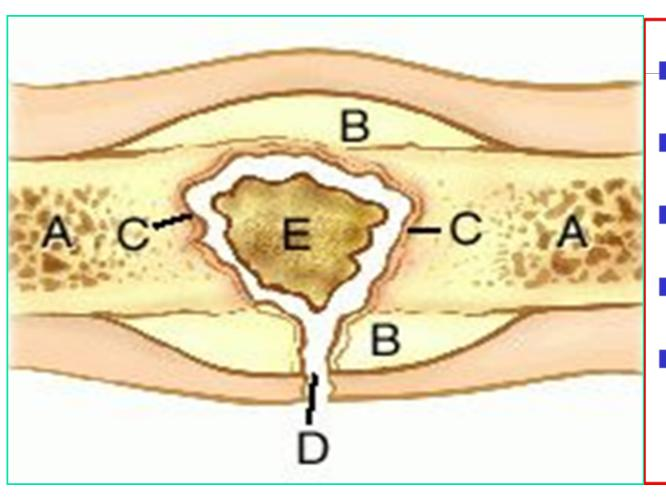

- (A) bone
- (B) new bone (involucrum)
- (C) granulations lining involucrum
- (D) cloaca
- (E) sequestrum.

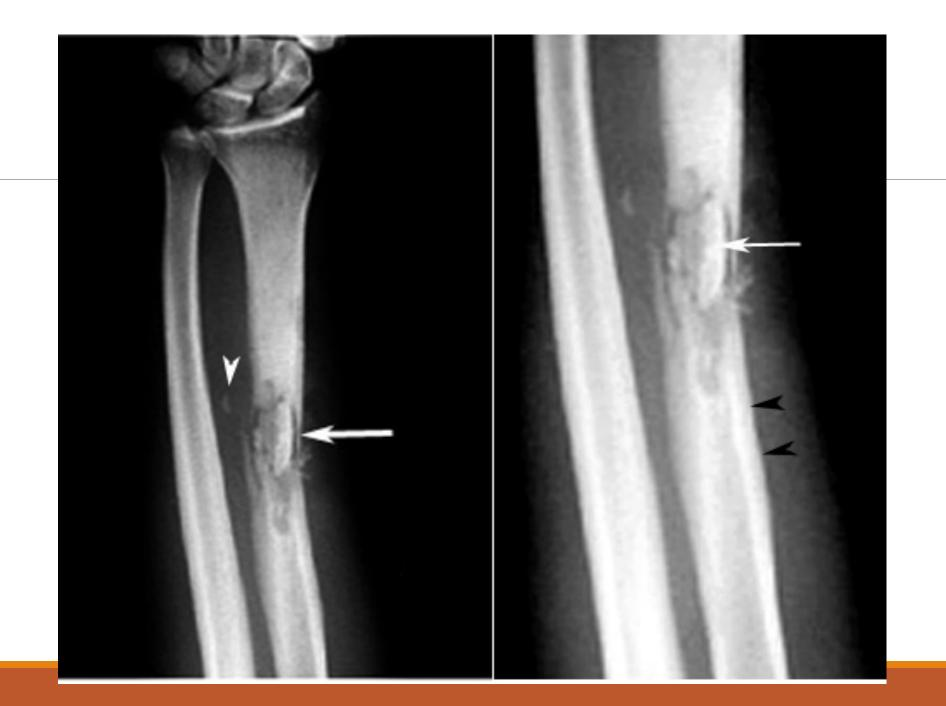

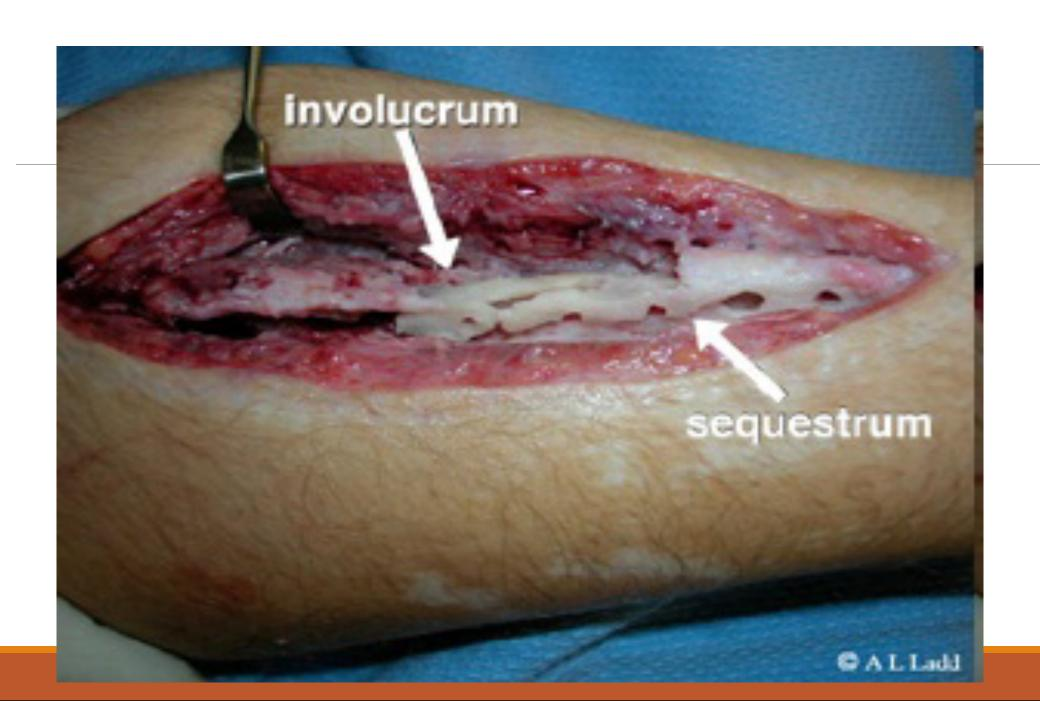

### **Clinical Presentation**

#### History (usually a child)

- Pain (Gradual), malaise, fever.
- History of a preceding URTI/ UTI, skin lesion. Surgery, trauma, open fracture

#### P/E

- Very tender limb
- Redness, warmth and edema
- Limited Range of motion (due to pain)

#### Clinical presentation in

- Infants (failure to thrive,irritable,tender,refuse feeding,decrease range of motion)
- Adults (back pain mainly)

# **Imaging**

>X-ray

For the first 10 days X-ray is normal: no bone findings (bone edema can be detected early via MRI, there is only soft tissue edema

- ➤ Periosteal reaction on X-ray which is the earliest sign of CHRONIC O.M.
- The sequestrum appears a bit whiter than normal bone on x-ray; because of the loss of normal bone structure

- ➤ MRI (bone vs soft tisuue infection ) 100% Sensitive (-ve MRI can rule out O.M) but not specific
- FNA: To confirm Dx (not performed if MRI is done)
- ►U/S: presence of an abscess

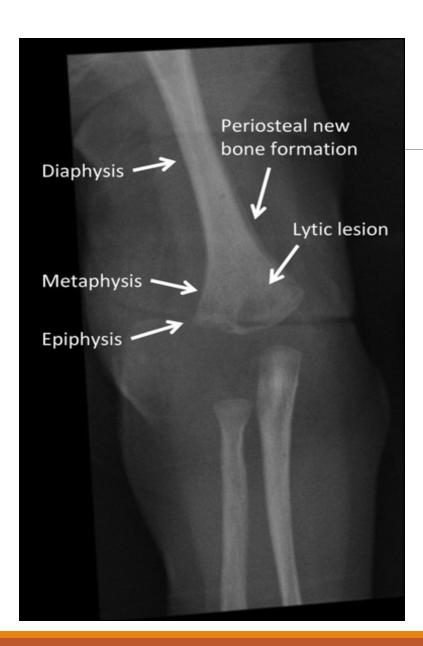

Bone destruction of head of 2nd metatarsal with periosteal new bone formation characteristic of osteomyelitis

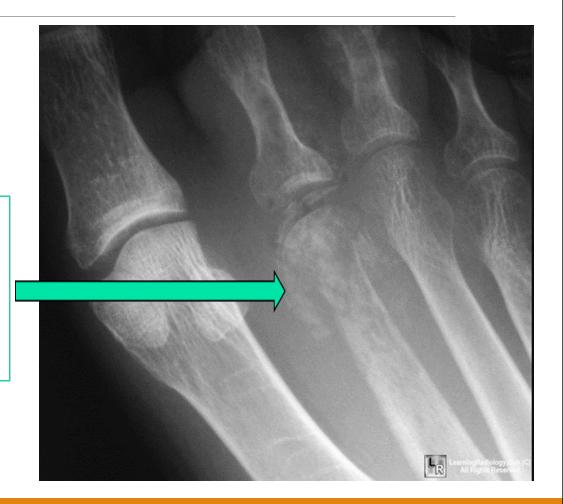

- -subperiosteal abscess
- -This represented early Staphylococcus osteomyelitis

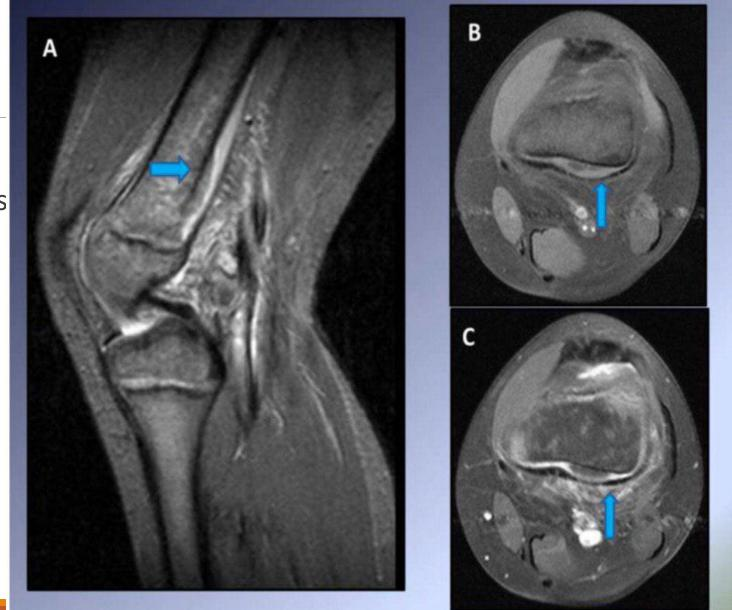

## Investigations

- 1. CBC: leukocytosis
- 2. CRP, ESR: elevated
- 3. Blood culture (+ve 30% of cases)
- 4. Aspiration Biopsy (Good, only 10-15% false negative) painful, preferably do an MRI before
- 5. Bone Biopsy for Culture (Definitive diagnosis of osteomyelitis)
- 6. Anti-staphaylococcus antibodies

## Differntial Diagnosis

Cellulitis: mcc is streptococcus pyogen

Septic arthritis

Streptococcal necrotizing myositis

Acute suppurative arthritis

Acute rheumatism

Sickle cell crisis

Gaucher's disease

### **Treatment**

- •Systemic IV Antibiotic  $\rightarrow$  Augmentin for 6 weeks, covers most of the bacteria (two thirds ) that causes acute osteomyelitis, the other  $\frac{1}{3}$  needs surgical debridement.
- Oral antibiotic have no role in bone infections
- •In ER → Cannula : Blood culture (+ve in 30% of cases) , IV fluids then IV ANTIBIOTICS

### Surgical Indications:

- 1- Failure to respond to antibiotics within 48 to 72 hrs, the patient comes with: Persistence of symptoms, Patient is still febrile, CRP is still elevated.
- 2- Chronic osteomyelitis.

## **Complications**

Chronic osteomyelitis

Septic arthritis

Growth disturbance

Septicemia

**DVT** 

Pulmonary embolism

# Subacute Hematogenous Osteomyelitis

Relatively mild (less virulent organism or patient resistant) staph

#### Common sites:

- Distal femur
- Proximal and distal tibia/ fibula
- Distal radius

Clinical picture ...child ..dull aching pain for several weeks(>3 months) ,localized pain , near a large joint often nocturnal , alleviated by aspirin

### Brodie's abscess

- A subacute OM, may persist for years before converting to a frank osteomyelitis (may present after conversion of a draining abscess extending from the tibia out through the shin )
- Occasionally acute osteomyelitis may be contained to a localized area and walled off by fibrous and granulation tissue

### Brodie's abscess

- Circumscribed, round or oval cavity 1-2 cm in diameter
- Most often seen on the tibial or femoral metaphysis
- Confused with Osteod osteoma(less than 1 cm)
- Treatment :- mainly surgery
- Imaging: CT

### **Brodie's Abscess**

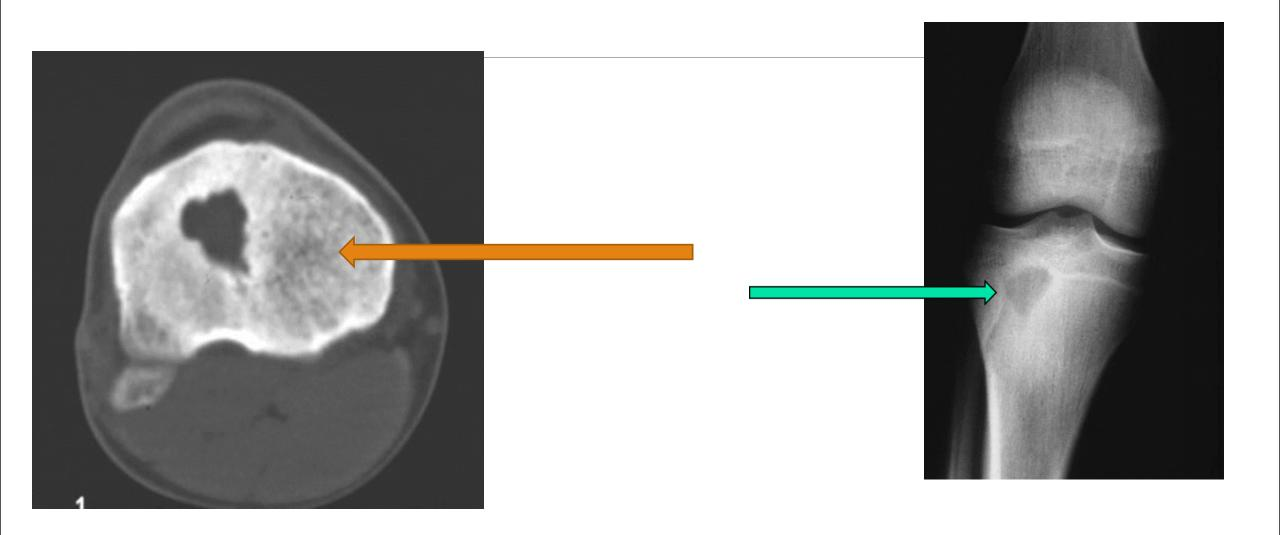

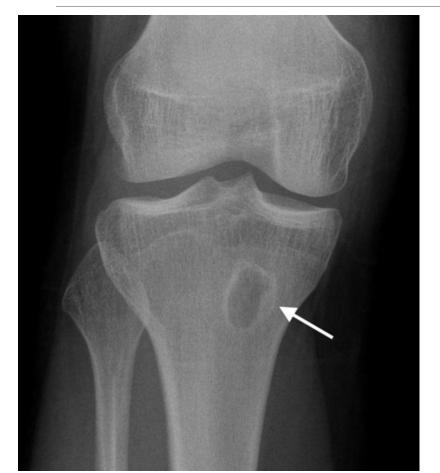

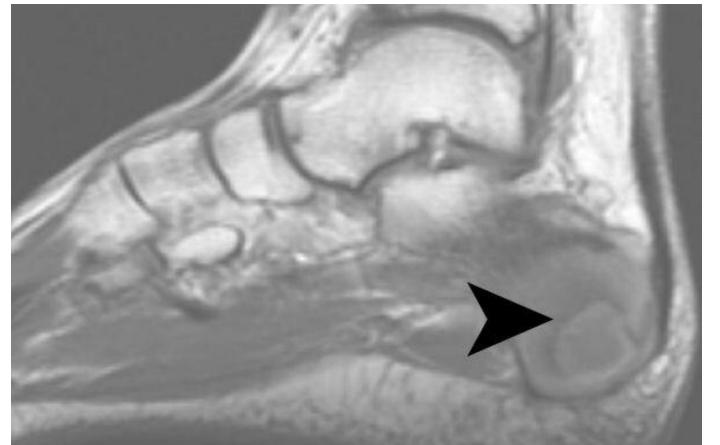

## investigations

WBCs: generally normal.

ESR: elevated in only 50% of patients.

Blood culture: usually negative.

Plain radiographs and bone scans: positive

## Chronic Osteomyelitis (>3wks)

- Follows acute infection
- Chronic from the start

M.C. Organism: Staph. Aureus

Sequestra are usually present (pathognomonic of chronic osteomyelitis)

#### Caused by:

- ➤ Acute osteomyelitis
- Open fracture
- Operation

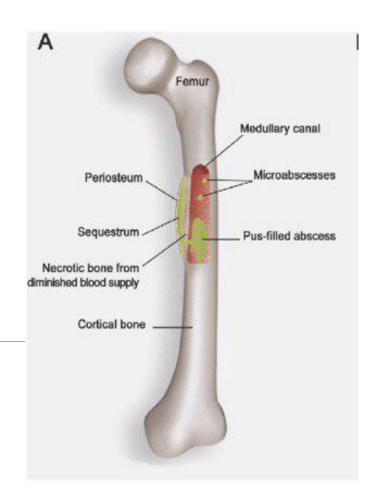

## Chronic Osteomyelitis

#### **Organisms**

- -Most common: mixed ( non healthy bone can attract different bacteria )  $\rightarrow$  50% S. Aureus
- Staph epidermis -> metal or screw implant with chronic presentation
- -Post op <u>acutely</u> → Staph S. Aureus a year later → Staph epidermis

# Chronic Osteomyelitis

#### Clinical Presentation:

- > Recurrent bouts of pain, redness and tenderness.
- Healed and discharging sinuses.
- $\triangleright$ X-ray Bone rarefaction ( $\downarrow$  density) surrounded by dense sclerosis and cortical thickening.
- > Sequestrum.
- ➢ Bone scan : reveal hidden foci with inflammatory activity .

# Chronic Osteomyelitis Treatment

Depends on the frequency of relapsing flare-ups.

#### Surgical

- Sequestrectomy
- Muscle flap transfer
- Ilizarov method (external fixation)

Antibiotics following surgery, not before to avoid altered cultures

### Posttraumatic Osteomyelitis

#### Open fractures

Staph. Aureus m.c.o

#### **Prophylaxis**

- Irrigation with normal saline or derivatives (3litres in GAI, 6 litres in GAII, 9 litres in GAIII)
- Sterile dressing
- Analgesia (narcotics)
- Splint
- Antibiotics (Augmentin till GA type II add gentamycin

### Postoperative Osteomyelitis

#### S. epidemidis is common

#### Predisposing factors:

- Debility
- Chronic disease
- Previous infection
- Steroid therapy
- Difficult or long operations
- Hematoma formation
- Wound tension
- Tight dressings or plasters
- Use of foreign material.

Treatment (Removal of implants, Abx ttt, revision for arthroscopy)

### Acute Suppurative Arthritis (Septic arthritis)

#### Microbiology

- Staph. aureus
- H. infleunzae (Common in children <4yrs)</li>

#### Clinical presentaion

Acute pain and swelling in a single large joint

#### Local signs:

- Superficial joints (tenderness, erythema, swelling)
- Pseudoparesis (restricted movement due to pain and spasm)
- Picture of septicemia in infants.

## Septic arthritis

most common site in paediatrics is the hip

in adults, the knee.

It's a TOP MEDICAL EMERGENCY! Needs to be operated within 8 hours

#### Route of infection:

- OHematogenous
- Dissemination from acute osteomyelitis focus
- Dissemination from acute soft tissue infection
- openetrating injury.
- oiatrogenic

## Septic arthritis

#### **Imaging**

- X-ray
  - Soft tissue swelling, widened joint space, periarticular osteoporosis
  - Narrowed joint space.
  - Bone destruction
- MRI
- Bone scan

#### **Investigations**

- Joint aspiration (confirmatory)
- Blood culture (+ve in 50%)
- CBC, ESR, CRP (not diagnostic)

# Septic arthritis Treatment & Complications

#### Treatment

- Drainage
- Antibiotics
  - Augmentin
  - 3<sup>rd</sup> generation cephalosporin

#### Complications:

- Dislocation (due to tense effusion)
- Epiphyseal destruction (Tom Smith's dislocation)
- Growth disturbance
- Ankylosis (late)

# Kocher Criteria to differentiate between septic arthritis and reactive arthritis

```
Groin pain with
```

1- inability to bear weight (most important)

2-T > 37.8

3-ESR > 40 or CRP > 20

4- White Blood Cell Count > 11.8

If all ..... More than 90 % septic arthritis

If nil ..... Less than 10% septic arthritis

If in doubt ..... Deal as septic

### Joint aspiration criteria for infection

White cell count > 50 000 diagnostic of infection

Neutrophils > 90% diagnostic

Bacteria on gram stain diagnostic

Positive culture is pathognomonic

### Tuberculosis

Bones and joints are affected in 5% of TB patients.

Vertebral bodies & large synovial joints mainly affected

#### Pathology

- Caseating granuloma
- Cold abscess

#### Vertebral TB

- Anterior part of vertebral body
- Gibbus

#### Joint TB

- Chronic monarthritis of a large joint.
- Ankylosis

# Tuberculosis Clinical Features

- Joint TB
  - Pain & swelling
  - Muscle wasting
  - Synovial thickening
  - Movement limitation
- Spine TB
  - Localized kyphosis
  - Weakness/ sensory deficit (when pus opens in the spinal canal)
  - Pott's paraplegia (if ttt is delayed)

## Tuberculosis X-Rays

- Tuberculous arthritis
  - Soft tissue swelling
  - Rarefaction of the bone
  - Narrowed, irregular joint space
  - Bone erosion.
  - Cystic lesions

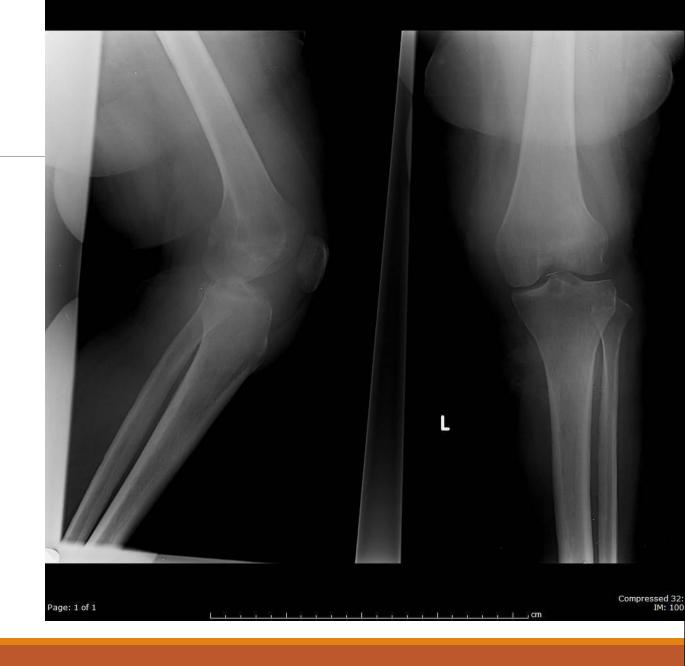

## Tuberculosis X-Rays

- Tuberculous spondylitis:
  - Localized bone erosion
  - Collapse in an intervertebral disc
  - Soft-tissue trace of paravertebral abscesses.

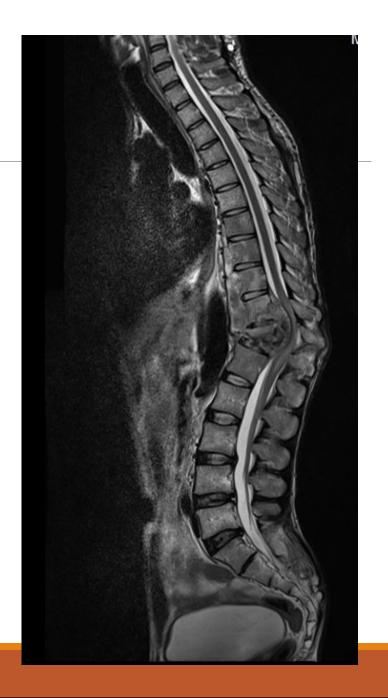

### Tuberculosis Treatment

#### **Antituberculosis chemotherapy**

- Rifampicin, Isoniazid & ethamutol (or pyrazinamide)
  - for 2 months
- Rifampicin & isoniazid
  - for 4 months

#### **Local measures:**

Rest, traction, and occasionally operation

# Thank You