X-rays:

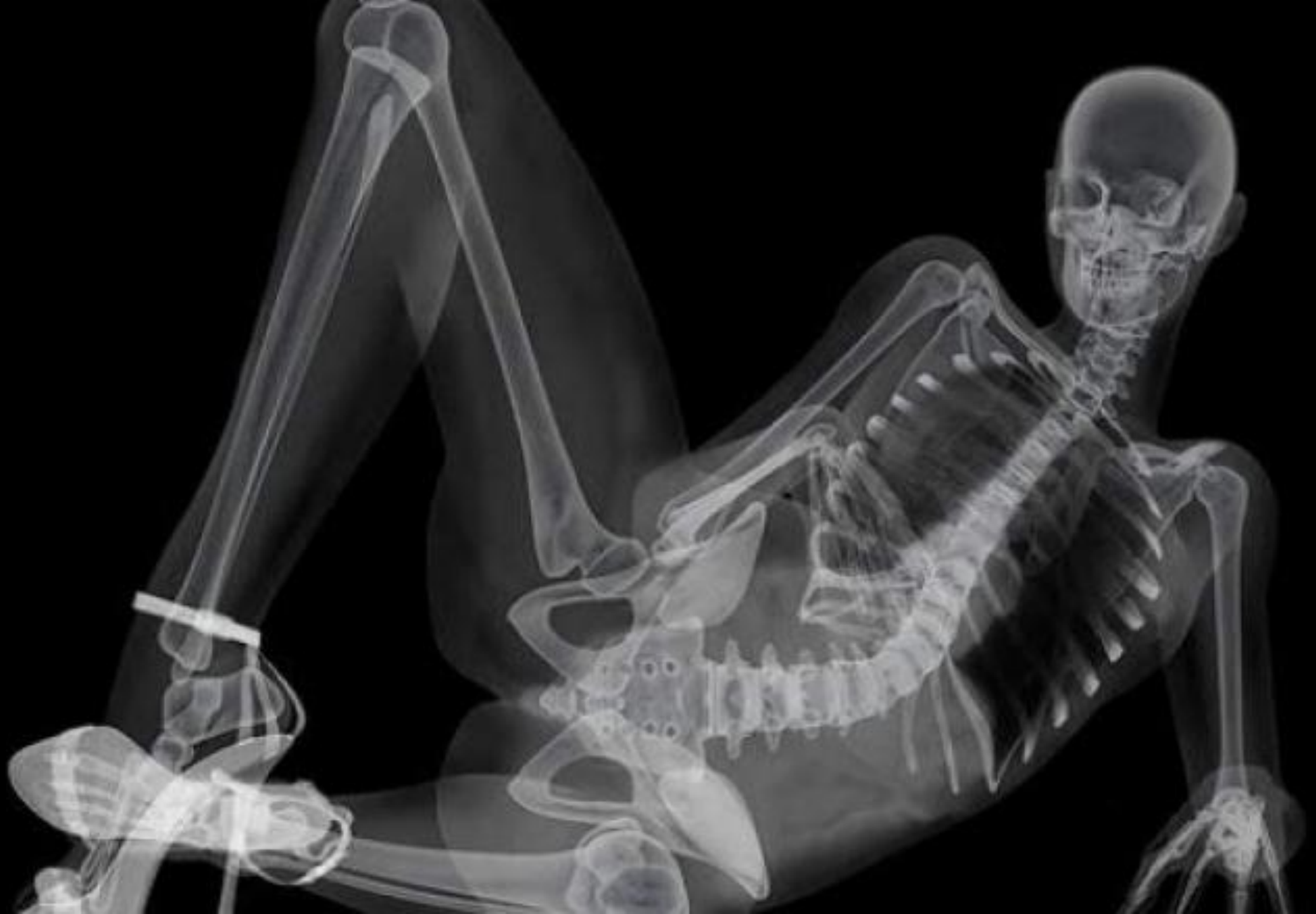

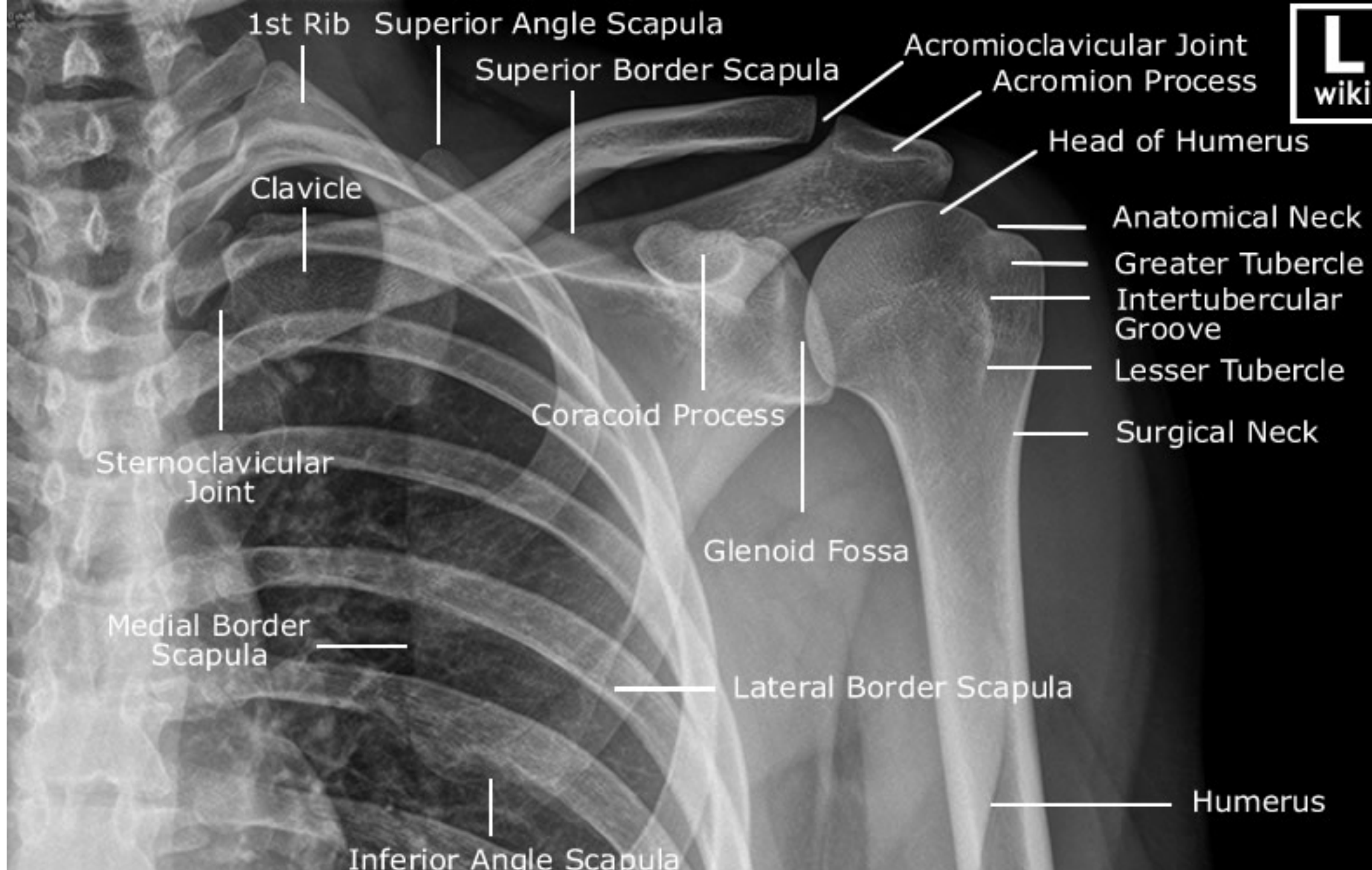

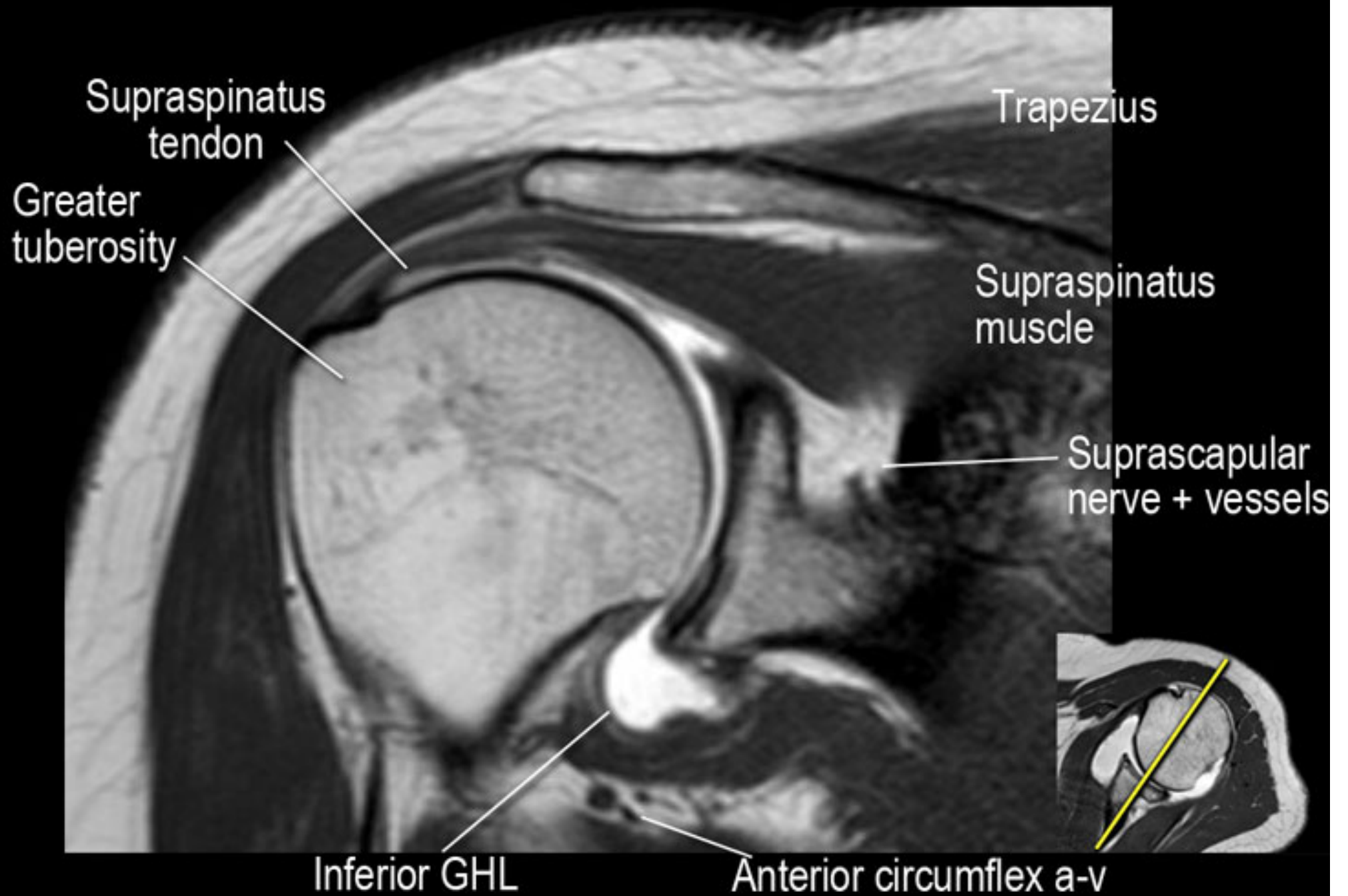

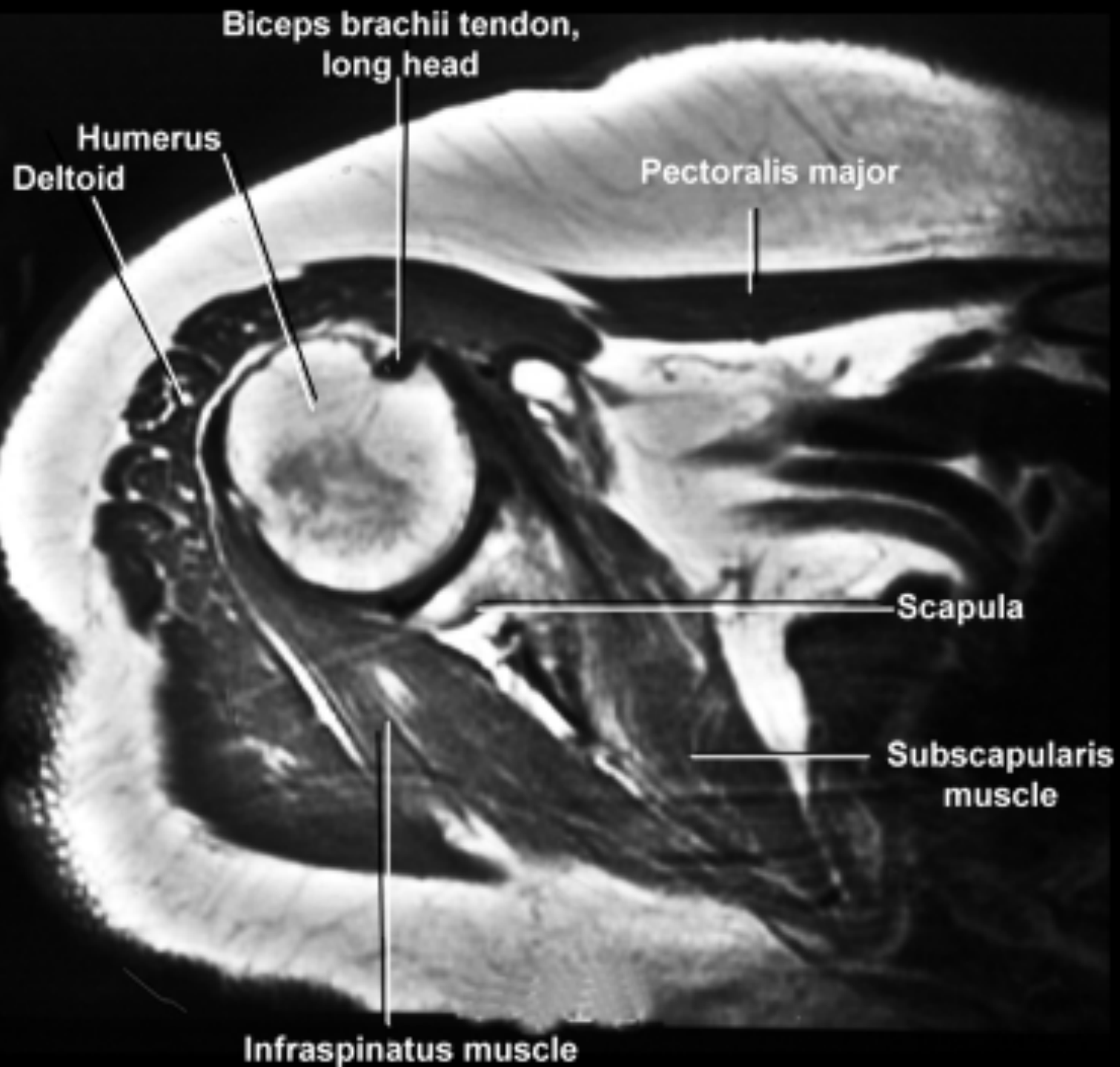

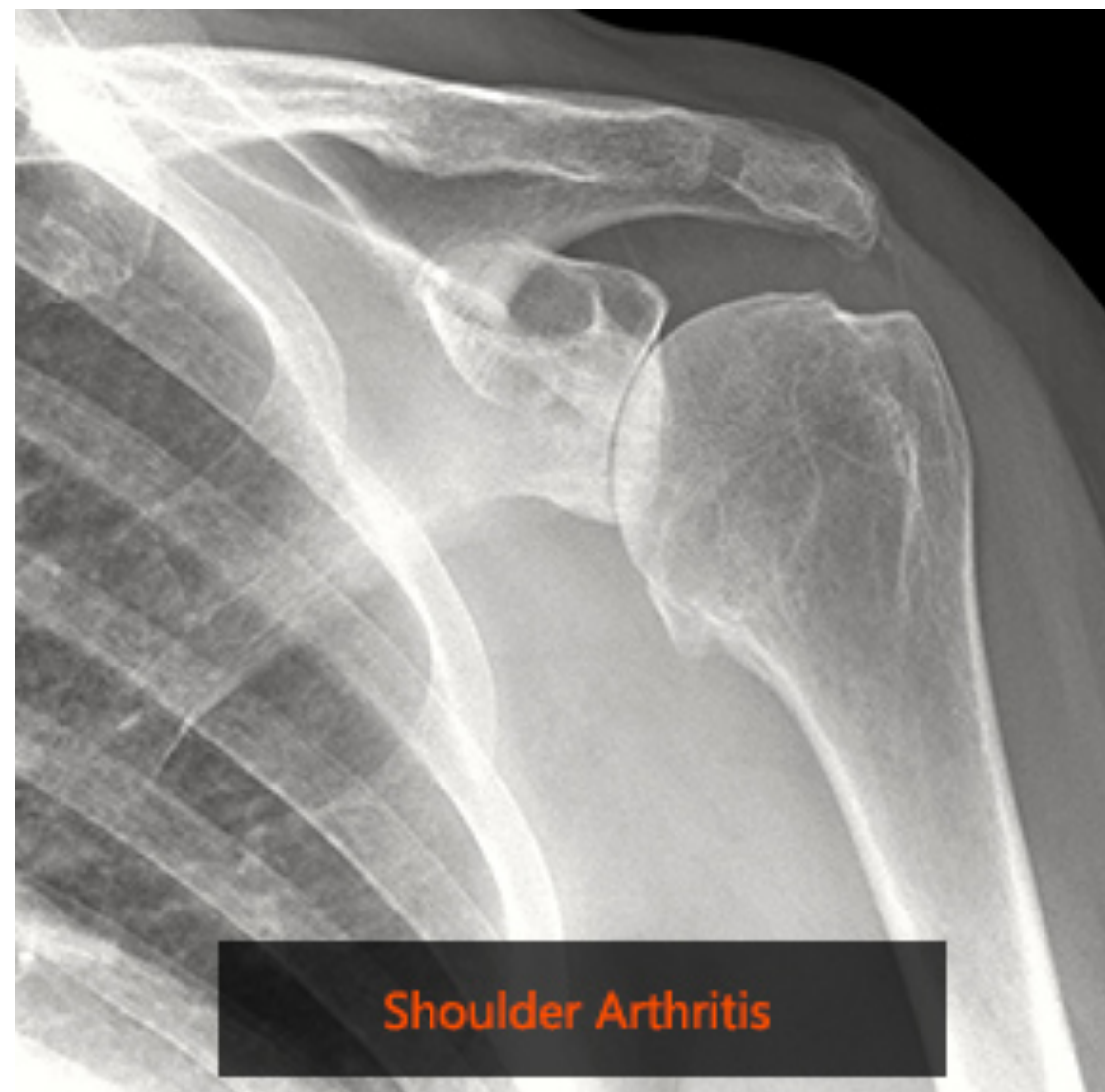

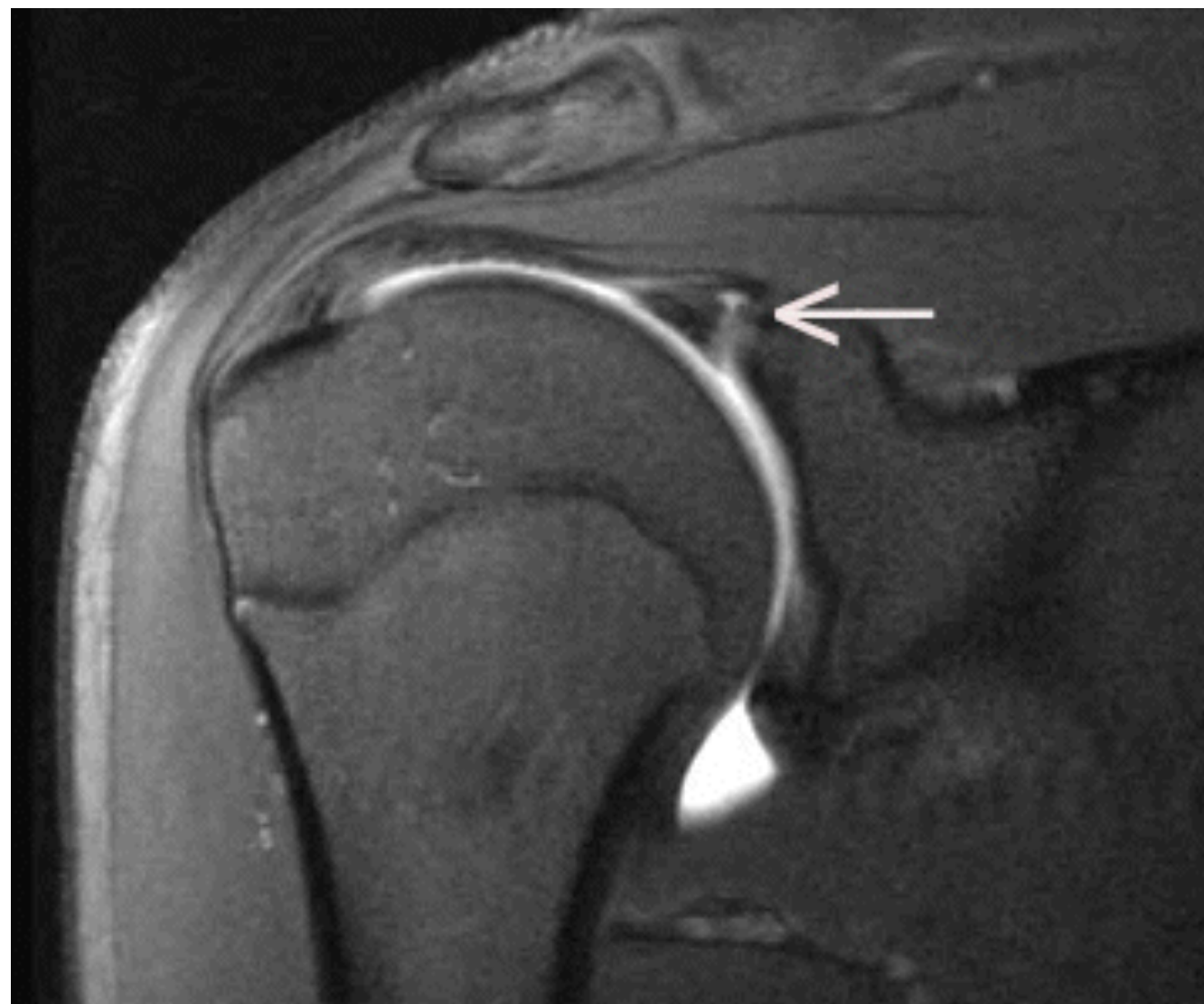

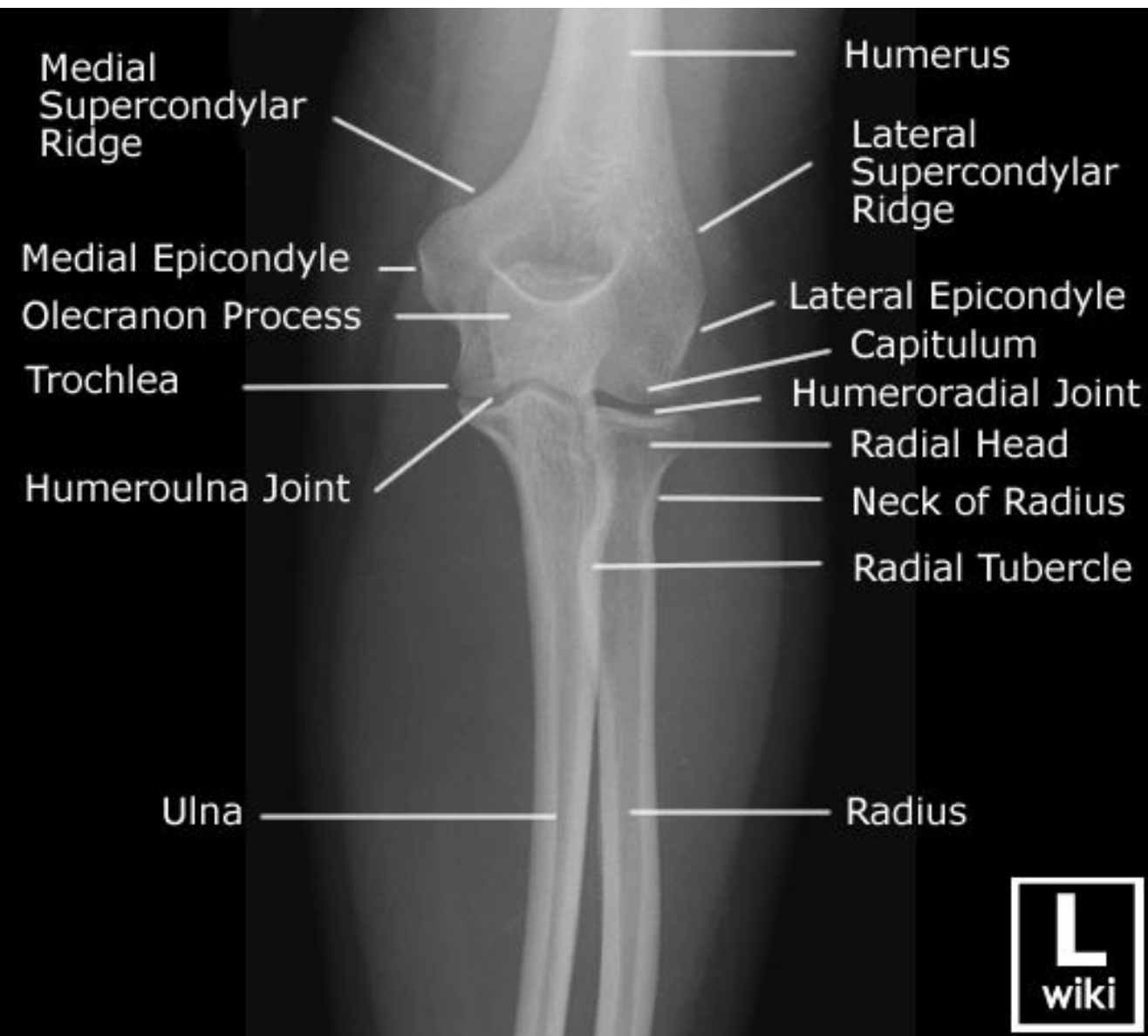

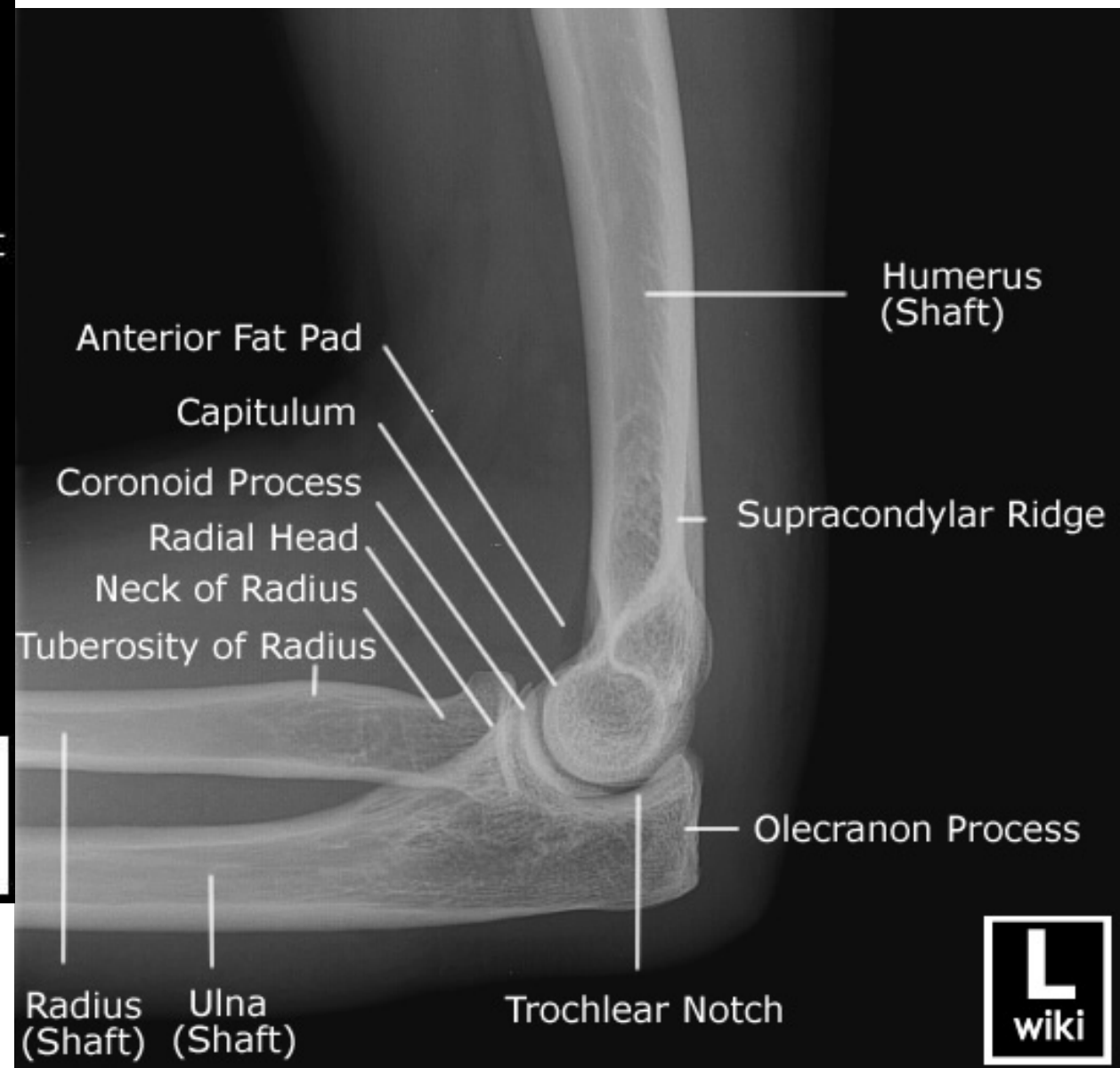

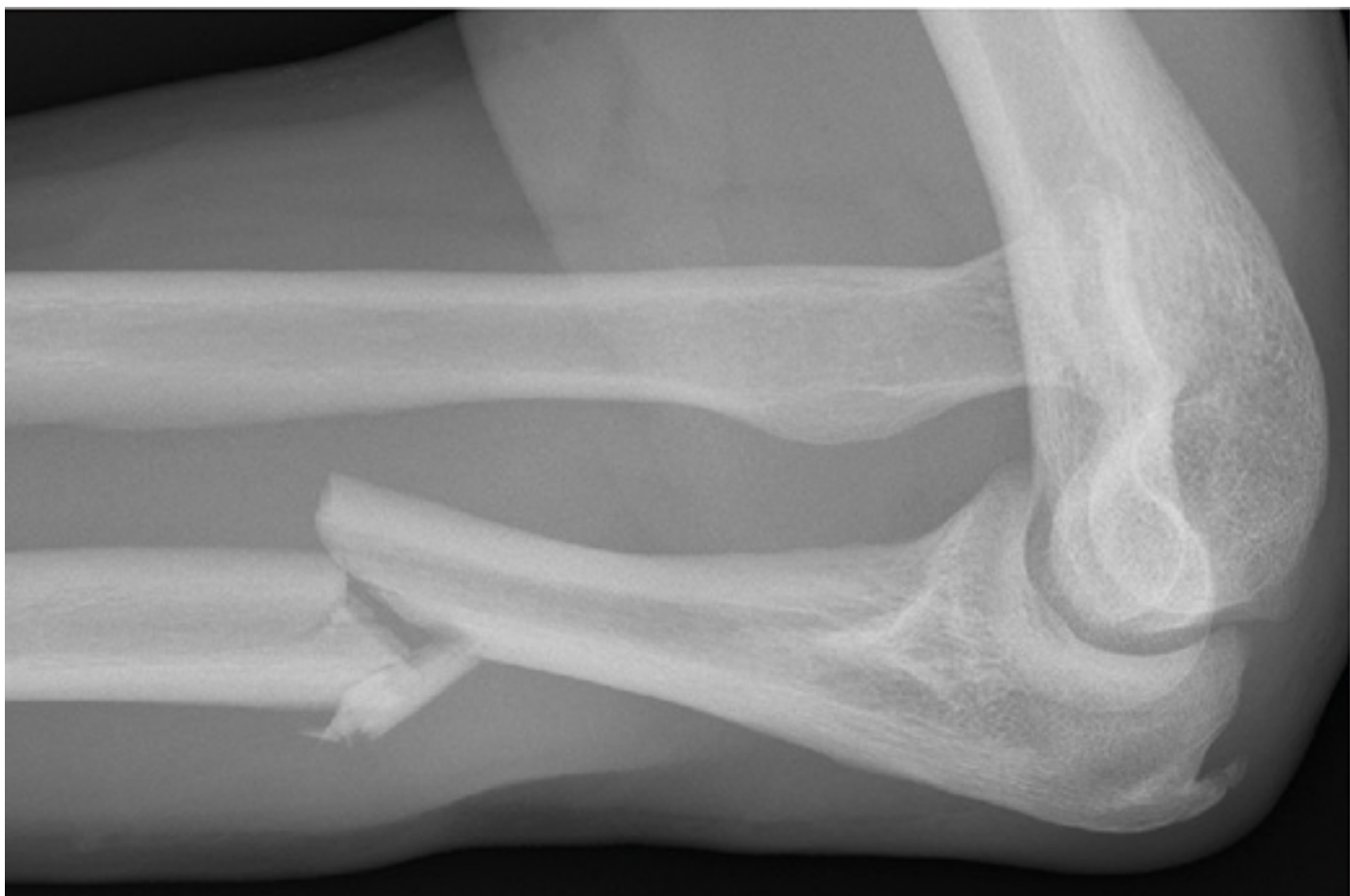

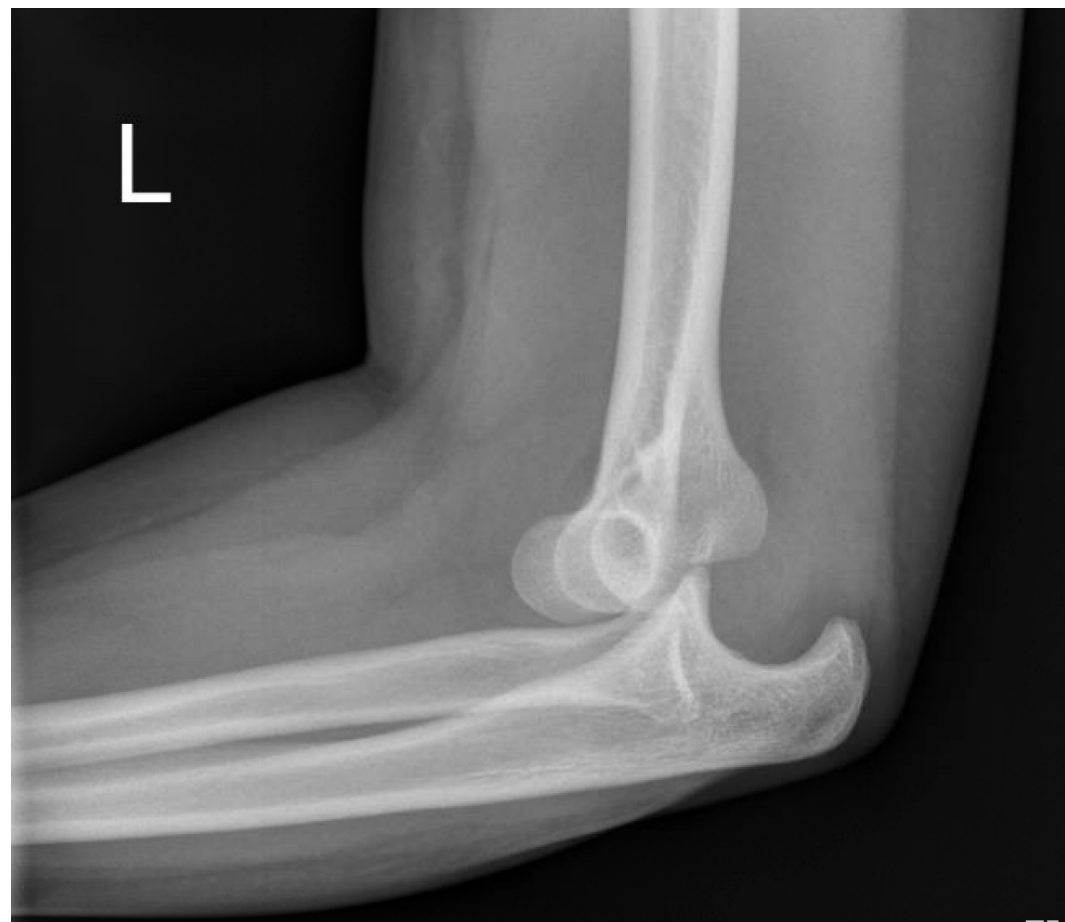

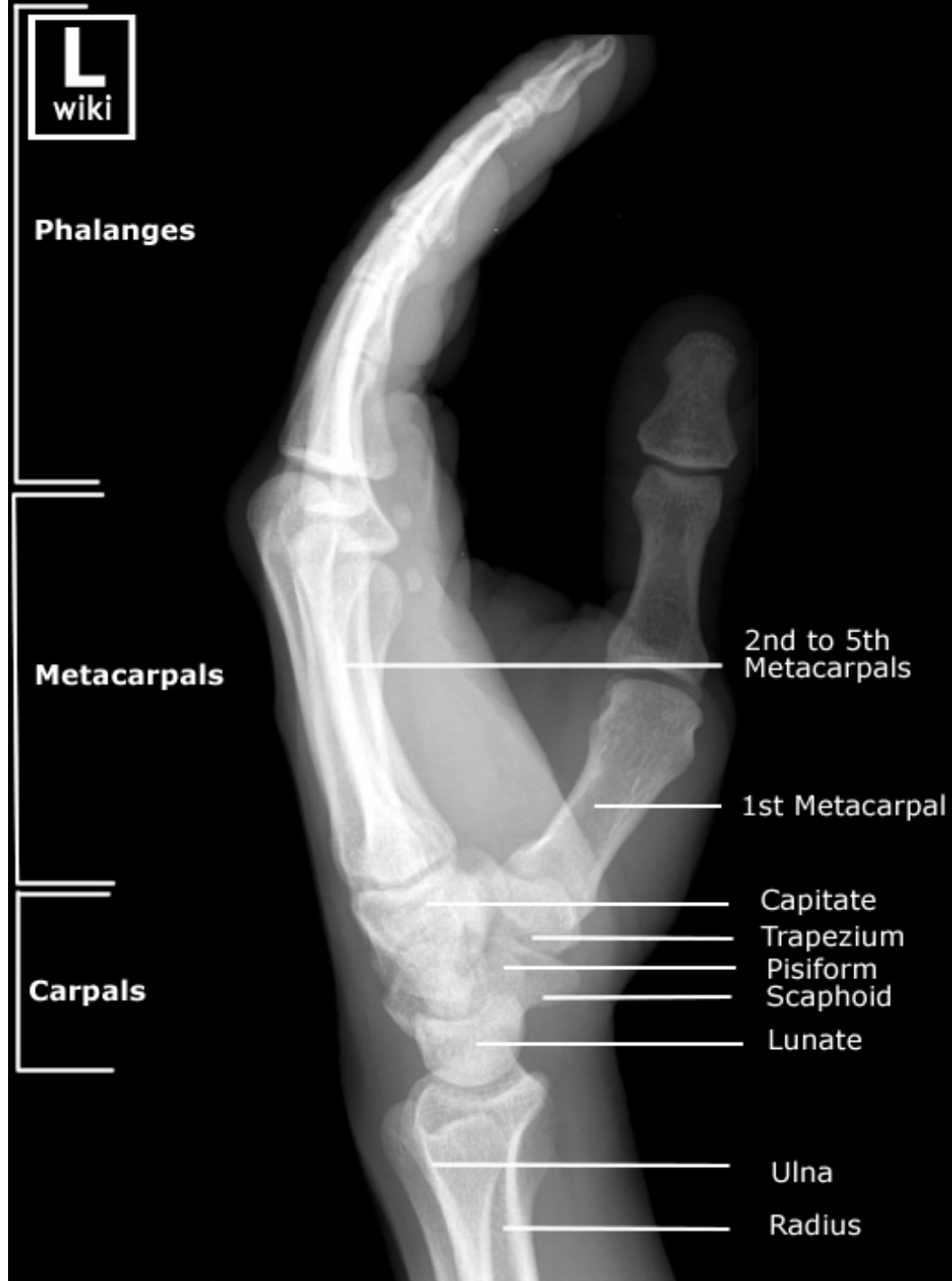

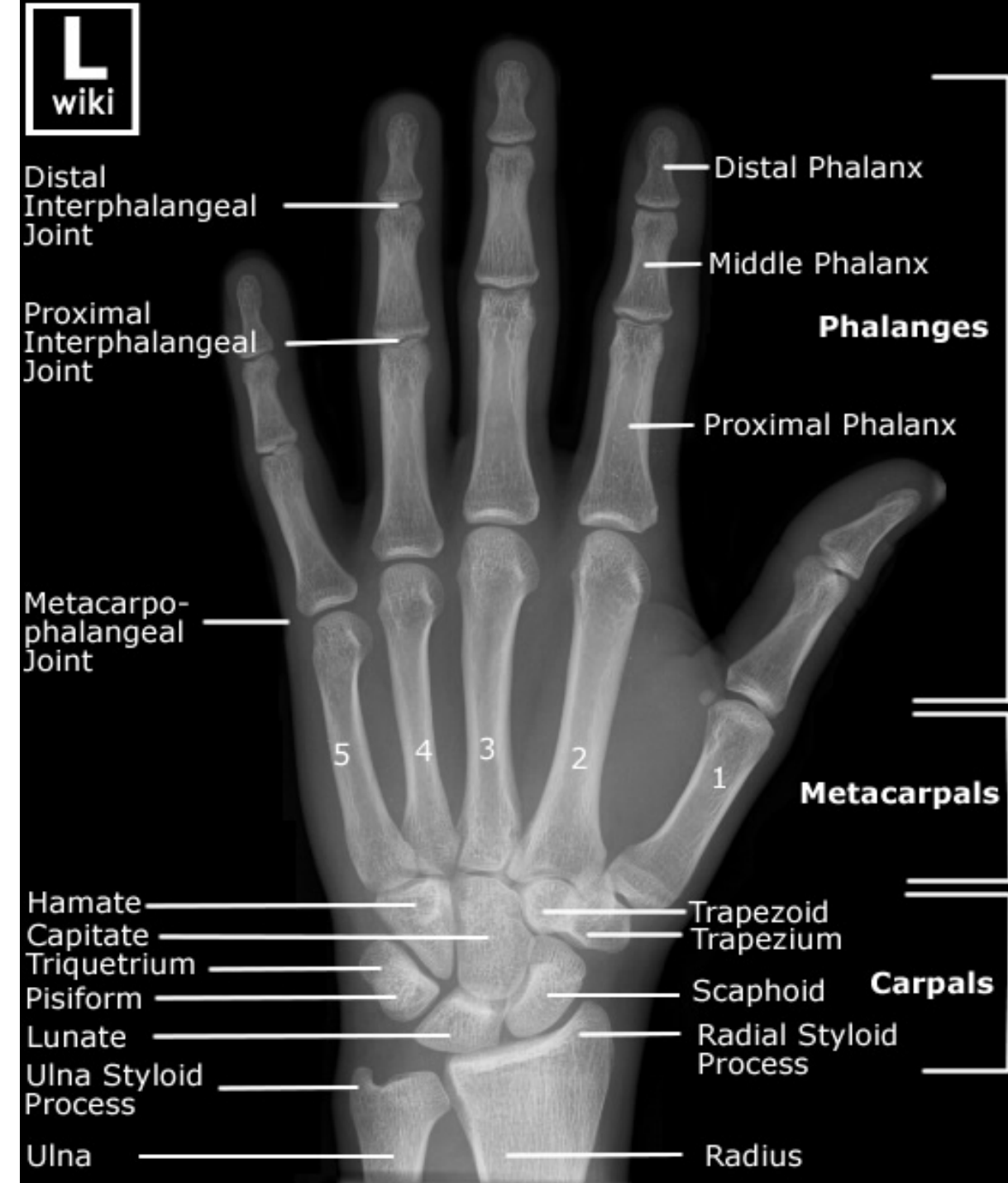

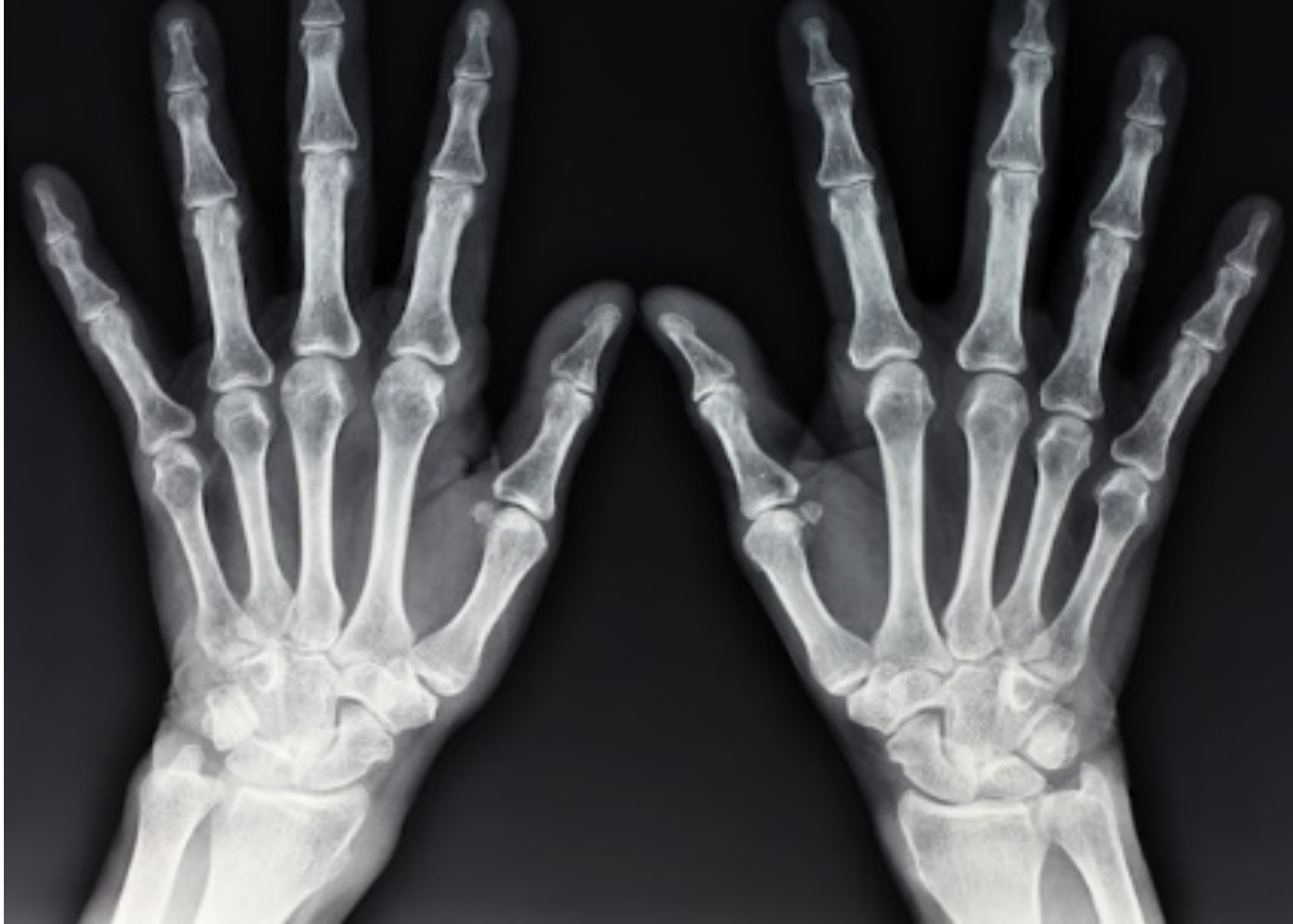

Distal
Interphalangeal
Joint

Proximal
Interphalangeal
Joint

Metacarpo-
phalangeal
Joint

Hamate

Capitate

Triquetrium

Pisiform

Lunate

Ulna Styloid
Process

Ulna

Distal Phalanx

Middle Phalanx

Proximal Phalanx

Phalanges

Metacarpals

Trapezoid

Trapezium

Scaphoid

Radial Styloid
Process

Radius

Carpals





